

# Temsirolimus interstitial lung disease diagnosis management

Author: Smolecule Technical Support Team. Date: February 2026

## Compound Focus: Temsirolimus

CAS No.: 162635-04-3

Get Quote

Cat. No.: S548071

## Temsirolimus-Induced ILD: Key Characteristics & Incidence

The table below summarizes the core quantitative data on **temsirolimus**-induced ILD, which is crucial for risk assessment during clinical trials and patient management.

Aspect	Key Data	Context / Source
Reported Incidence	19.8% during mTOR inhibitor treatment (in a cohort with mRCC) [1]	Higher than the 2.7% incidence with Sunitinib in the same study [1].
Typical Onset	Median <b>3.8 months</b> (Range: 1 - 21.5 months) [1]	ILD can occur after several weeks of treatment.
Delayed Exacerbation	Cases reported <b>40 days</b> after last dose [2]	Highlights need for vigilance even after drug discontinuation.
Common Symptoms	Cough (69.2%), Dyspnea (shortness of breath), Fever [1] [3]	Symptoms are often nonspecific.
Radiological Patterns	Ground-glass opacities, patchy infiltrates in a peribronchovascular distribution [3] [2]	Observed on High-Resolution Computed Tomography (HRCT).

Aspect	Key Data	Context / Source
BAL Cellularity	Lymphocytic (42.9%) or Eosinophilic (28.6%) [1]	Based on Bronchoalveolar Lavage (BAL) analysis.
Mortality	Can be fatal; case report of death despite steroids [2]	Overall, no ILD-related deaths in a case series of 26 patients [1].

## Diagnostic & Monitoring Protocols for Research

A definitive diagnosis of drug-induced ILD (DIILD) is one of exclusion, requiring ruling out of alternative causes such as infection, cardiac failure, or disease progression [4] [5]. The following diagnostic workflow and monitoring tools are recommended.



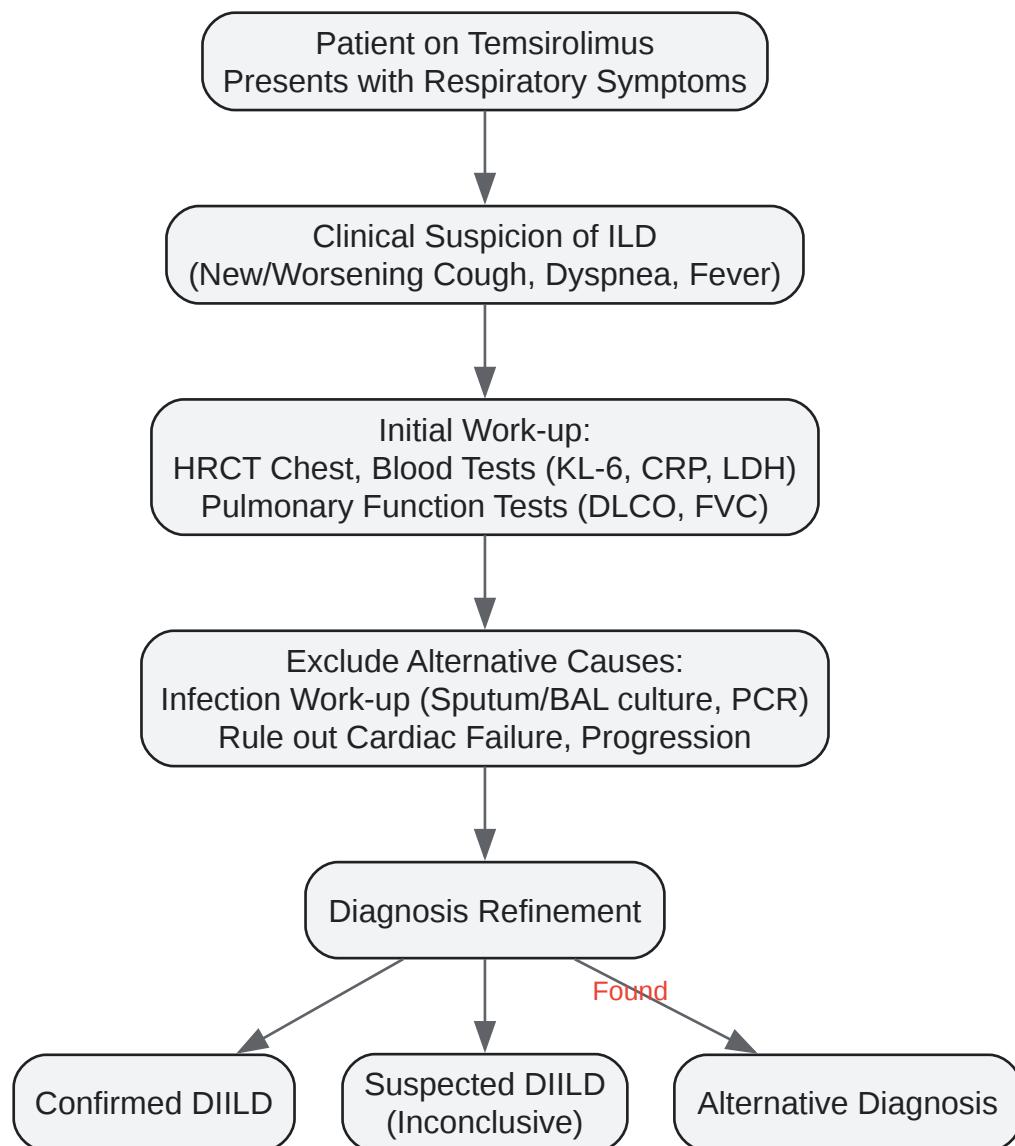

Click to download full resolution via product page

## Key Diagnostic & Monitoring Methodologies

- **High-Resolution Computed Tomography (HRCT):**
  - **Protocol:** Non-contrast chest CT with thin-section (1-1.25 mm) collimation and reconstructions using a high-spatial-frequency algorithm. Scans should be performed in full inspiration.
  - **Key Findings:** Look for ground-glass opacities, consolidations, septal thickening, and fibrotic changes. In **temsirolimus** cases, patterns are often patchy and peribronchovascular [3] [2].
- **Pulmonary Function Tests (PFTs):**

- **Protocol:** Conduct according to American Thoracic Society/European Respiratory Society (ATS/ERS) criteria. Serial measurements of **Diffusion Capacity for Carbon Monoxide corrected for Hemoglobin (DLCOc)** and Forced Vital Capacity (FVC) are critical [6].
- **Data Interpretation:** A significant decline in DLCOc (e.g.,  $\geq 2$  standard deviations from baseline) is a sensitive marker for ILD and can help differentiate it from other respiratory diagnoses. A rapid decrease may predict severe ILD requiring drug discontinuation [6].

- **Serum Biomarkers:**

- **Protocol:** Collect serum samples at baseline and regular intervals during treatment. Analyze levels of biomarkers such as Surfactant Protein D (SP-D) and YKL-40.
- **Data Interpretation:** Elevated levels or a significant increase from baseline in SP-D and YKL-40 have shown good sensitivity and specificity for discriminating everolimus-induced ILD from alternate causes [6]. These are promising tools for early detection and monitoring.

- **Bronchoscopy with Bronchoalveolar Lavage (BAL):**

- **Protocol:** Performed to rule out infectious organisms and for cellular analysis. BAL fluid should be sent for bacterial, viral, and fungal cultures, PCR, and cytology for differential cell count.
- **Data Interpretation:** A lymphocytic or eosinophilic predominance on BAL cellularity can support a diagnosis of drug-induced lung injury and help guide therapy, with eosinophilic ILD often requiring pulsed steroid therapy [1].

## Management Guidelines & Therapeutic Strategies

The management of **temsirolimus**-induced ILD is primarily based on severity grading and clinical judgment, as high-quality prospective studies on treatment are lacking [5]. The following strategies are derived from clinical series and case reports.

Action	Description	Evidence / Context
<b>Drug Interruption/Discontinuation</b>	First and most critical step upon suspicion of ILD.	Standard practice for all suspected DIILD [1] [4] [5].
<b>Corticosteroid Therapy</b>	Used for moderate to severe cases. Pulsed doses for severe or eosinophilic ILD.	Common management; eosinophilic ILD may require pulsed steroids [1] [2].

Action	Description	Evidence / Context
Dose Reduction & Re-challenge	After resolution, re-exposure at a reduced dose may be feasible in some patients.	Reported as a successful strategy in a case series; requires careful monitoring [1].
Switch to Another mTORi	Consider switching from Sirolimus to Everolimus if mTOR inhibition is essential.	Case report shows resolution of Sirolimus-induced ILD after switch to Everolimus [3].

## Key Takeaways for Professionals

- Vigilance is Critical:** ILD is a class effect of mTOR inhibitors like **temsirolimus**. Implement proactive monitoring protocols (symptoms, PFTs, biomarkers) from therapy initiation and continue even after discontinuation, as delayed exacerbation can occur [2].
- Diagnosis by Exclusion:** There is no pathognomonic sign for DIILD. A robust diagnostic workup must rigorously exclude infections and other competing causes [4] [5].
- Utilize Functional and Biochemical Data:** **DLCO** from PFTs and serum biomarkers like **SP-D** and **YKL-40** are highly valuable, objective tools for early detection, diagnosis, and assessing severity [6].

### Need Custom Synthesis?

Email: [info@smolecule.com](mailto:info@smolecule.com) or Request Quote Online.

## References

1. Interstitial lung disease during targeted therapy in metastatic renal cell carcinoma: a case series from three centres - PubMed [pubmed.ncbi.nlm.nih.gov]
2. A case of delayed exacerbation of interstitial lung disease after discontinuation of temsirolimus - PubMed [pubmed.ncbi.nlm.nih.gov]
3. Sirolimus-induced interstitial lung disease and resolution after conversion to everolimus - PMC [pmc.ncbi.nlm.nih.gov]

4. Cancer therapy-related interstitial lung disease - PMC [pmc.ncbi.nlm.nih.gov]
5. Drug-Induced Interstitial Lung Disease: A Systematic Review [mdpi.com]
6. Prospective Study of Drug-induced Interstitial Lung Disease in ... [pmc.ncbi.nlm.nih.gov]

To cite this document: Smolecule. [Temsirolimus interstitial lung disease diagnosis management].

Smolecule, [2026]. [Online PDF]. Available at:

[<https://www.smolecule.com/products/b548071#temsirolimus-interstitial-lung-disease-diagnosis-management>]

### Disclaimer & Data Validity:

The information provided in this document is for Research Use Only (RUO) and is strictly not intended for diagnostic or therapeutic procedures. While Smolecule strives to provide accurate protocols, we make no warranties, express or implied, regarding the fitness of this product for every specific experimental setup.

**Technical Support:** The protocols provided are for reference purposes. Unsure if this reagent suits your experiment? [Contact our Ph.D. Support Team for a compatibility check]

**Need Industrial/Bulk Grade?** Request Custom Synthesis Quote

## Smolecule

Your Ultimate Destination for Small-Molecule (aka. smolecule) Compounds, Empowering Innovative Research Solutions Beyond Boundaries.

### Contact

**Address:** Ontario, CA 91761, United States  
**Phone:** (512) 262-9938  
**Email:** info@smolecule.com  
**Web:** [www.smolecule.com](http://www.smolecule.com)